

GLOBAL JOURNAL OF MEDICAL RESEARCH: A NEUROLOGY AND NERVOUS SYSTEM Volume 14 Issue 1 Version 1.0 Year 2014 Type: Double Blind Peer Reviewed International Research Journal Publisher: Global Journals Inc. (USA) Online ISSN: 2249-4618 & Print ISSN: 0975-5888

Electrophysiologically Guided Multitarget Stereotactic Intractable Epilepsy Surgery in Patients with Complex Epileptic Systems

By Sozari A. Chkhenkeli, George S. Lortkipanidze, Tamas N. Rakviashvili, George E. Magalashvili, Eteri Sh. Bregvadze, Alexander Otarashvili & Tamar Sh. Gagoshidze *The University of Chicago, United States*

Abstract- Objective: The purpose of this study is to achieve beneficial treatment outcomes for severe intractable epilepsy patients using neurophysiologically guided stereotactic multitarget surgery.

Material and methods: Ninety-three patients (64 men, mean age 25 y (SD – 11 y, range 6-57 y), mean duration of illness 18 y (range 3-36 y) underwent multitarget stereotactic cryosurgery guided by pre- and intraoperative depth electrode (stereoelectroencephalography – SEEG) evaluation. Multiple unilateral and bilateral amygdalatomies, partial anterior and total hippocampotomies, cingulotomies, fornicotomies, CM and DM thalamotomies, postero-medial hypothalamic, Forel-H-tomies, and fasciculus uncinatus lesions in individual combinations were performed according to SEEG findings.

Keywords: complex epileptic systems, intractable epilepsy, neurophysiologic guidance, psychoemotional disturbances, stereotactic multitarget epilepsy surgery.

GJMR-A Classification : NLMC Code: WL 370, WL 385

ELECTROPHYSIOLOGICALLYGUIDEDMULTITARGETSTEREDTACTICINTRACTABLEEPILEPSYSURGERYINPATIENTSWITHCOMPLEXEPILEPTICSYSTEMS

Strictly as per the compliance and regulations of:



© 2014. Sozari A. Chkhenkeli, George S. Lortkipanidze, Tamas N. Rakviashvili, George E. Magalashvili, Eteri Sh. Bregvadze, Alexander Otarashvili & Tamar Sh. Gagoshidze. This is a research/review paper, distributed under the terms of the Creative Commons Attribution-Noncommercial 3.0 Unported License http://creativecommons.org/licenses/by-nc/3.0/), permitting all non-commercial use, distribution, and reproduction in any medium, provided the original work is properly cited.

Electrophysiologically Guided Multitarget Stereotactic Intractable Epilepsy Surgery in Patients with Complex Epileptic Systems

Sozari A. Chkhenkeli ^α, George S. Lortkipanidze ^σ, Tamas N. Rakviashvili ^ρ, George E. Magalashvili ^ω, Eteri Sh. Bregvadze [¥], Alexander Otarashvili [§] & Tamar Sh. Gagoshidze ^x

Abstract- Objective: The purpose of this study is to achieve beneficial treatment outcomes for severe intractable epilepsy patients using neurophysiologically guided stereotactic multitarget surgery.

Material and methods: _ Ninety-three patients (64 men, mean age 25 y (SD – 11 y, range 6-57 y), mean duration of illness 18 y (range 3-36 y) underwent multitarget stereotactic cryosurgery guided by pre- and intraoperative depth electrode (stereoelectroencephalography – SEEG) evaluation. Multiple unilateral and bilateral amygdalatomies, partial anterior and total hippocampotomies, cingulotomies, fornicotomies, CM and DM thalamotomies, postero-medial hypothalamic, Forel-H-tomies, and fasciculus uncinatus lesions in individual combinations were performed according to SEEG findings.

Results: The SEEG studies revealed the existence of complexly organized multistructural epileptic systems in cases of long-standing severe intractable epilepsy. Engel's (1993) Class I outcome was achieved in 51%, worthwhile improvement (Classes II-III) was observed in 28% and no worthwhile improvement (Class IV) was observed in 21% of all patients. Remarkable normalization of the psycho-emotional state was achieved for patients with pre-surgical behavioral problems. No seizure, or cognitive, or memory states worsening was observed in this cohort of patients. The follow-up for seizures and behavioral abnormalities was up to10 years.

Conclusion: Multitarget electrophysiologically guided stereotactic surgery can have a beneficial effect on seizure frequency and severity, and normalize psycho-emotional state and behavior in long-standing intractable epilepsy patients. We did not postsurgical decline in cognitive domain of our patients, and the benefits of seizure control using this technique, im our opinion,outweigh possible risk of cognitive decline.

Keywords: complex epileptic systems, intractable epilepsy, neurophysiologic guidance, psycho-emotional disturbances, stereotactic multitarget epilepsy surgery.

I. INTRODUCTION

ccording to widely accepted criteria, the potential candidates for resective intractable epilepsy surgery should have a detectable epileptic focus

localized outside of the eloquent cortical areas and, in cases of temporal lobe epilepsy, within one temporal lobe. Adherence to these criteria leaves no hope for a large group of disabled patient with severe intractable epilepsy-induced epilepsy and psycho-emotional disturbances, and limits the cohort of potential candidates for successful epilepsy surgerv. multicenter study [1] demonstrated that 30% of patients who underwent presurgical evaluations for resective epilepsy surgery ultimately did not have surgery because of multifocality of seizures, localization of epileptic focus (foci) within eloquent cortical areas, or the risk of severe postsurgical memory impairment. For these patients, leaving seizures uncontrolled may result in further decline of speech, memory, learning, emotional stability, or cognitive and psychosocial dysfunction, leading to dependent behavior and a restricted lifestyle.

However, localization or approachability of an epileptic focus is not the only limitation. Contemporary epilepsy surgery is directed mainly against a solitary epileptic focus whereas intractable epilepsy may be considered as a dynamic multifactoral process with complexly and multistructurally organized epileptic networks [2-15]. Conventional resection of most active elements of these epileptic networks is hard to perform, but stereotactic method offers a possibility to conduct simultaneous surgery on the key elements of epileptic network. The outcomes of the previous stereotactic surgeries with small lesions targeted also to the sole epileptic focus or neural pathway were not found to be as favorable as those obtained with standard temporal resections [16]. To summarize the existing experience with stereotactic lesional treatment of epilepsy, it is necessary to understand that there are particular reasons that lead to the failure of stereotactic method for epilepsy treatment. In many clinics, these surgeries have been performed using "standardized" operations, without detailed detection of the "architecture" of the pathologic intracerebral network (epileptic system), without detailed neurophysiological analysis of the interrelations between key elements of these epileptic and without modification of surgeries systems, according the needs of each individual patient.

2014

Year

Author α : Department of Neurology, The University of Chicago, Chicago, U.S.A. e-mail: sozari@neurology.bsd.uchicago.edu

Author $\sigma \rho \oplus \neq \$ \chi$: Department of Functional Neurosurgery, Epilepsy Surgery Center, The Saradzhishvili Institute of Clinical and Experimental Neurology, Tbilisi, Georgia.

Furthermore, it could be that not all key elements of the epileptic system were lesion allowing the remaining parts to transform and continue their activity if left intact. Our experience suggests neurophysio; ogically guided precise stereotactic surgery, which impacts key multitarget elements of the epileptic systems, may frequently lead tp reorganization and normalization of the brain activity resulting in successful clinical outcomes.

II. PATIENTS AND METHODS

a) Patients

This study included a highly selected cohort of 93 long-standing intractable epilepsy patients (64 men, mean age 25 y (SD- 11 y, range 6-57 y), mean duration of illness 18 y (SD- 9.63, range 3-36 y), and the frequency of seizures occurrence ranged from 6 to 70 Most of these patients were clinically per month. defined as intractable temporal lobe epilepsy patients with a likelihood of complexly organized epileptic systems, including limbic-thalamic structures. Seizure manifestations included complex partial seizures with and without secondary tonic-clonic generalization, "primary" generalized seizures with elements of psychomotor seizures. Most of the patients were additionally incapacitated by psycho-emotional and behavioral disturbances (Tables 1 and 2). Multiple presurgical scalp EEGs, long-term video-EEG monitoring and telemetric EEG recordings revealed bitemporal and multifocal independent, as well as bilateral synchronized interictal and ictal epileptiform abnormalities (Table 3).

| Types of epileptic seizures* | Number of patients |
|--|-----------------------|
| Complex partial seizures (CPS) with frequent secondary fast or delayed generalization | 42 |
| Clinically "primarily" generalized seizures with "postictal" automatisms | 34 |
| CPS or "primarily" generalized seizures with postictal lateralizing neurological deficit | 31 |
| CPS with postictal twilight states | 23 |
| Clinically "primarily" generalized seizures with elements of partial motor seizures | 19 |
| Drop-attacks-like seizures with subsequent tonic stiffening | 17 |

* Types of seizures are described not just according to Classification but with important clinical and behavioral phenomenology. Most of patients exhibited more than one type of seizures.

Table 2 : The main clinical manifestations of the psycho-emotional and behavioral disturbances

| Types of the psycho-emotional and behavioral manifestations* | Number of patients |
|---|-----------------------|
| Interictal chronic depression | 43 |
| Interictal hypersexuality** | 13 |
| Interictal acute psychotic states concomitant with "forced normalization " of EEG | 11 |
| Interictal emotional excitement, anxiety | 23 |
| Preictal changes of mood, irritability, fear, explosiveness, and anxiety | 52 |
| Postictal fear and/or anxiety | 14 |
| Postictal psychotic states, anger attacks, excessive hypersexual behavior | 12 |

* Table 3 mirrors the main types of the psycho-emotional and behavioral manifestations. Many of patients demonstrated more than one pattern of an abnormal psycho-emotional state and frequent transformation of one psycho-emotional state into another.

** We do not describe hyposexuality, which is common for temporal lobe epilepsy and less disturbing to everyday life.

Table 3 : EEG characteristics of the scalp video-EEGs or telemetrically captured seizures

| EEG patterns of seizures* | Number of patients |
|---|--------------------|
| Temporal unilateral with or without generalization | 13 |
| Temporal unilateral \rightarrow contralateral temporal mostly with generalization | 22 |
| Temporal unilateral \rightarrow contralateral fronto-parietal with or without generalization | 13 |
| Bitemporal independent with or without generalization | 25 |
| Bitemporal bilaterally synchronous mostly with instantaneous generalization | 8 |
| Temporal unilateral \rightarrow ipsilateral frontal \rightarrow contralateral frontal with generalization | 11 |
| Temporal unilateral \rightarrow bilateral frontal with generalization | 7 |

| Multifocal (mostly anterior frontal or posterior temporal) with generalization | 14 |
|---|----|
| "Forced normalization " of EEG with "primary" generalized seizures** | 10 |
| Temporal lobe electrodecremental event \rightarrow temporal ipsilateral with generalization | 31 |
| Diffuse electrodecremental event with "primary" generalization | 27 |

* This Table presents the main electrographic abnormalities, which were dominant in the recorded interictal and ictal EEGs. Arrows indicate a direction of seizure spread detectable in the EEG and chronic SEEG.

** Forced normalization of EEG could be observed in patients with focal temporal epileptic focus on EEG, bitemporal abnormalities, as well as, in patients with multifocal and diffuse epileptiform activity.

The patients we have studied have been divided into two groups, A and B, different from each other by the degree of neurophysiologic analysis of the clinico-EEG/SEEG data and by the number and volume of stereotactic lesions. Group A included 31 patients (39 surgeries) whose EEG/SEEG data were assessed only from the point of view of localization of the putative epileptic focus. In this group, the goal of the patient's evaluation was to detect a restricted epileptic focus, supposedly responsible for the full clinical set of symptoms, and stereotactic lesions were limited in number and the size of the lesion according to existing surgical practices.

Group B consisted of 76 patients (62 patients + 14 patients from Group A with unsatisfactory surgical outcome who underwent reoperation) included in Group B were operated on using multitarget electrophysiologically guided lesioning of the key elements of the individually organized epileptic systems. The extent of surgery was planned according to the results of the preand intrasurgical investigation in each particular patient. The age, clinical, electrophysiological, CT, MRI, and neuro-psychological status of patients in Group A and Group B were similar, and their treatment outcomes were comparable.

b) Pre-surgical evaluation

As a rule, AEDs were temporary reduced, and at least two spontaneous seizures documented by longterm video/EEG, video/telemetric EEG/SEEG monitoring were required during the pre-surgical evaluation. In the assessment of the patients psychoemotional state, attention was focused on the interictal, immediately preictal and postictal manifestations. The neuropsychological battery included the adapted Wechsler (WAIS & WISC) Scales, TAT, MMPI and Rorschach tests. Patients' evaluations revealed different degrees of the temporo-limbic system involvement with putative lateralization in some cases Most patients had an IQ ranging from low-average to average, exhibited both verbal and nonverbal memory difficulties, indicating bitemporal dysfunction, and displayed interictal psychotic profiles on the MMPI. To assess memory, we selected a number of the most frequently occurring common nouns, paying particular attention to their length (max. 2-4 syllables). In the memory examination, during the one tesr the patient was presented with series of ten words and a short (5-6 word) sentence presented verbally twice. The second test included ten word lists and series of material that cannot verbalized readily, such as places, unfamiliar faces, or abstract designs and drawings presented visually for one minute. Memory assessment was based on the ability of patients to reproduce presented material after five minutes.

c) Decision making

The results of neurologic, EEG, CT, and MRI evaluations in this cohort of patients, especially in the Group B patients, were inconclusive about the site of seizure origin. The results of the assessment of cliniconeurophysiologic data, including neuro-psychological assessments, served as the basis for an elaboration of the preoperative hypotheses about the organization of the putative individually organized epileptic system and indications for invasive SEEG-evaluations for the detection of the key elements of these systems. Concurring with the statement that a proposed operation for an epileptic patient cannot be safely based on a general hypothesis, and should only rest on knowledge of the functional organization of the epileptic system, we did not make standardized preoperative decisions about the extent of surgery. The final decision about the lesioning of specific brain structures involved in the individual epileptic system was made during surgery, and was based on the cumulative assessment of the pre- and intrasurgically obtained information.

III. SURGERY

a) Surgery, methods

Stereotactic operations were performed using Talairach's stereotactic frame. Electrode insertion was usually performed under local and neurolept anesthesia with $N_2O + O_2$ ventilation. Subsequent intrasurgical diagnostic studies and lesions were performed in extubated awake patients receiving local anesthesia. Temporal lobe mesiobasal structures were located using an axis of reference constructed on the temporal horn fiducially points [17]. Amygdala and hippocampal structures and exact locations of the intracerebral electrodes were defined by intrasurgical orthogonal televentriculography using water-soluble contrast

2014

Year

agents. Thalamic, subthalamic, and hypothalamic structures were reached by coordinates related to AC-PC line, saggittal midline, and a proportional grid according to thalamic size. The SEEG electrodes and lesional tools for evaluation/lesion of the thalamo/subthalamic structures were usually inserted using tangential approach. The cingular, fornical, anterior commissure, and temporal lobe instruments were usually inserted through a lateral approach [17].

b) Surgery, targeting

Hippocampus. In several cases, we used a posterior longitudinal approach to the hippocampus, but our study demonstrated that this approach does not always allows to reach a whole hippocampal volume using just two fiducially points: entry point and uncus [18]. That is the reason why we prefer the lateral approach to different parts of hippocampus. For a "total" hippocampotomy on the side of putative dominant epileptic focus, we usually performed three lesions of different volume, intending to maximally include the intraventricular part of structure as corresponding to the CA1-CA3 fields of the cornu Ammonis [19]. The epileptic focus activity recorded by each SEEG electrode's five contacts determined the volume of the lesion. Anterior hippocampotomy was limited to the head of hippocampus, including its intraventricular part, the digitationes hippocampi, and an extraventricular or uncal part primarily targeted on the inferior and medial part of CA1 (Sommer) sector as most vulnerable part of hippocampus. The CA1 sector of hippocampus is a source of hippocampo-cortical output to the prefrontal and orbito-frontal cortex [20, 21] and appears to be an important target for surgery.

Fornicotomy. Pursuing the goal to perform total hippocampotomy (stereotactic "hippocampectomy"), we usually performed a fornicotomy ipsilateral to the subtotal hippocampotomy in the compact part of the fornical columns at the level of anterior commissure to prevent the possible spread of epileptic activity from the remaining posterior part of hippocampus to the mamillary body, thalamus, and cortex.

Amygdala. A total amygdalatomy was usually performed in isolation, or on the side of dominant epileptic focus and total hippocampotomy. Contralateral amygdalatomy, when it was performed, was usually centered on its basal, lateral, and central nuclei which have limbic function and output to the dorsomedial thalamic nucleus, and then to the prefrontal cortex, as well as to the lateral hypothalamus and tegmental area. The right amygdalatomy usually was performed slightly larger than left, because of the interhemispheric asymmetry of human amygdalas [22, 23].

Cingulum. Anterior cingular cortex (field 24 of Brodman) and cingulum bundle. Cingulotomies were performed to remove both anterior cingulate cortex and

the cingular bundle in cases with apparent involvement anterior cingular area in seizure spread. of Intraoperative cerebral angiography was used for the precise targeting of the limbic part of the gyrus cunguli located between callosal and calloso-marginal sulci and for preventing hemorrhagic complications. Callosomarginal sulcus is often doubled, and more frequently, it is doubled in the right hemisphere. In such cases, the specifically limbic cortex is limited to the internal segment of gyrus. The secondary branches of the A2 segment of the anterior cerebral artery very well outline these anatomical peculiarities. Beside that, the diameter of the left A2 is bigger, and the difference in diameters can be about 0.2-5.0 mm. The intraoperative angiography allows the precise targeting of the limbic cortex, as well as avoiding hemorrhagic complications [24]. Special attention was given to the lesion extent in the coronal plane, because it has been stated that sometimes the lesion might not involve the cingulum bundle [25].

Forel-H- fields. Campotomy. Campotomy was performed in the cases of fast frontal and prefrontal seizure spread and motor generalization to intercept the descending impulses and elevate the threshold of motor structures in order to reduce or avoid the clinical tonic-clonic seizure component [26]. The Forel-H- fields was targeted in cases with apparent involvement of this area in seizure spread and was centered on the prerubral area, aiming at the H3 field uniting H1, H2 fields and zona incerta, which receives prefrontal motor afferents. Cryogenic lesions in this area never exceed 4mm in diameter.

Postero-medial hypothalamotomy. Posteromedial hypothalamotomy was performed in patients with seizure-related aggressive behavior and hypersexual abnormalities, and SEEG verification of hypothalamic involvement into the seizure discharge propagation. The 4-5 mm diameter target was chosen according to Sano [27] and was located 1 mm anterior and 3-4 mm inferior to the CA-CP line midpoint, 1-3 mm lateral to the wall of third ventricle.

The fornicotomies, cingulotomies, Forel-Htomies, and postero-medial hypothalamotomies were performed not as single-target epilepsy surgeries as it was introduced by their authors, but as lesions of important epileptic system parts performed simultaneously with lesion of dominant epileptic focus (foci).

c) Surgery, SEEG evaluation, functional probes

Intracerebral electrodes for chronic and intrasurgical SEEG evaluations and functional probes with direct stimulation, local polarization and cooling of deep brain structures were described earlier [28]. EEG/SEEG recordings (DC-80 Hz bandpass) were obtained with a 20-channel Alvar recording system (Alvar-Electronic, France). Local diagnostic bipolar stimulations (usually 0.5-5.0 mA, 0.1-0.2 ms, 0.5-1.0 s)

2014

were performed using Nihon-Kohden (Tokyo, Japan) stimulators and constant-current square pulses of alternate polarity with parameters chosen to avoid tissue damage [29]. The pharmacological provocation and augmentation of focal epileptic activity was achieved with i.v. administration of 50 -100 mg Brevital (Metohexital) and 25 mg/20 s Bernegride (Megimide) until the emanation of epileptic focus activity [30].

The temporary reversible "shut-off" of deep brain structures was achieved with local reversible cooling and/or local low-intensity (0.5-1.0 mA) anodic polarizations. This allowed us to evaluate the interrelations of the epileptic system elements and avoid the postsurgical activation of the previously less active brain structures after lesion of the dominant focus [3, 28, 31].

The intraoperative study protocol consequently included: 1) recording of interictal electrical activity, spontaneous focal subclinical and spreading epileptic activity; 2) diagnostic electrostimulation of the elements of putative epileptic system; 3) reversible "shut-off" of active elements of these systems; 4) pharmacological augmentation and provocation of epileptic activity and discharges. Each next step in this protocol was performed 5-10 min after returning the SEEG/EEG activity to the baseline. To prevent clinical seizures, 10 mg Valium was usually administered to the patient after the final pharmacological stage of study.

During independent assessment (SCh, GL, and ShB) of the SEEG/EEG data, the most important patterns were: 1) absence of spontaneous epileptic activity; 2) focal intermittent epileptic activity or discharges in one of the recorded structures; 3) spread of this epileptic activity to brain structures of same anatomical/functional level (i.e. amygdalar activity to the hippocampus and vice versa); 4) spread of epileptic activity beyond the lobar limits of one hemisphere (i.e. spread of amygdala-hippocampal activity to the homolateral frontal lobe); 5) involvement of symmetrical contralateral structures; 6) spread of deep brain activity to the contralateral scalp EEG; 7) the sequence of discharge spread and generalization; 8) temporary focal suppression of activity in one of brain structures during a focal subclinical seizure in another, or augmentation of epileptic activity during the temporary "shut-off" of an epileptic focus.

d) Surgery, lesioning

The electrophysiological criteria for lesioning were:

- a) prevalence of interictal activity from one side, obvious and reiterative following changes in interictal activity in one temporal lobe to changes in the temporal lobe with a prevalence of spike activity;
- b) stable onset of subclinical and clinical seizures from the same temporal lobe;
- c) stereotyped initial clinical manifestation of seizures;

d) apparent unilateral CT, MRI, and positive ventriculography changes. Additionally, the mutually suppressive interactions of hippocampal epileptic foci heralding possible activation of another hippocampal epileptic focus after the ablation of one of them [28] served as an indication for bilateral hippocampal surgery. Cryolesions (freezing) of the epileptic foci tissue were performed using a portable cryosurgical device producing precisely calibrated and volume-controlled lesions [32].

e) Post-operative evaluation and follow-up

Postoperatively, the EEG and neuropsychological status of all patients were evaluated twice during their two-week hospital stay; 87 patients were evaluated in 3 and 6 m, 78 - after one year, 53 - after two years, 31 - after five years, and 17 patients after 10 years of surgery. Additional multiple EEG evaluations were performed in between these established times. Postsurgical changes in intellectual, memory, and language were additionally assessed based on self-reports, as well on the reports of family members.

All 93 patients were evaluated and operated on at the Center of Functional Neurosurgery and Epilepsy Surgery of *The Institute of Clinical and Experimental Neurology*, (Tbilisi, Georgia).

The experimental protocol was approved by the Institutional Medical Council (an analogy of the Institutional Review Board) with written informed consent being obtained from all patients or their guardians.

IV. Results

The outcomes of surgery in Group A patients were in general not as good as expected. The exception was a considerably better outcome in five patients who received an additional stereotactic amygdalatomy with partial anterior hippocampotomy contralateral to the previous unsuccessful anterior temporal lobectomy because of activation of the contralateral temporal lobe epileptic focus after their first surgery (Table 4).

| Table 4 : Types of surgeries performed for Group A patients and their outcomes with respect to seizures (follow-up |
|--|
| 1-5 years) |

| Times of | Current. | Sid sur | e of gery | Outcomes of surgery | | | | | | | | | | | | |
|--|-----------|------------|--------------|---------------------|-----|------|---|---|-----|-------|---|------|--------|---|------|---|
| Types of | Surgery | | | | Cla | ss I | | | Cla | ss II | | Clas | ss III | C | lass | V |
| | | R | | А | В | С | D | Α | В | С | D | Α | В | Α | В | С |
| 1. Unilateral VL-th | alamotomy | 2 | 1 | - | - | - | - | - | - | - | - | - | - | - | 3 | - |
| 2. Unilateral amy | gdalatomy | 1 | 3 | - | - | - | - | - | - | - | - | - | - | 1 | 3 | - |
| 3. Bilateral amygo | dalatomy | 6 | 6 | - | - | - | - | 1 | 2 | 1 | - | - | - | 1 | 1 | - |
| 4. Consecutive ur amygdalatomy+ ant. hippocam | | 1 | 2 | - | - | - | - | - | - | - | - | - | 2 | 1 | - | - |
| 5. Unilateral amyg + hippocampoto | | 7 | 3 | - | - | 1 | - | - | 2 | - | - | 4 | - | 3 | - | - |
| 6. Unilateral amyo + ant. hippocam | | 3 | 2 | 2 | 1 | - | - | - | - | - | - | 2 | - | - | - | - |
| Total | lesions | 20 | 17 | | | | | | | | | | | | | |
| TOLA | patients | | | 2 | 1 | 1 | - | 1 | 4 | 1 | - | 6 | 2 | 6 | 7 | - |

* The interval between consecutive unilateral surgeries was 8 months.

** These five patients received stereotactic amygdale-hippocampal surgery after an unsuccessful anterior temporal lobectomy and postsurgical activation of the contralateral epileptic focus. The interval between consecutive surgeries was approximately one year.

Meticulous analysis of the already performed surgeries results and growing clinical and SEEG data revealed the complicated interrelations between the ipsiand contralateral brain structures, and variable paths of seizure spread and generalization in our cohort of patients.

Accordingly, our goals for patients' evaluation and surgery were expanded. The pre- and intraoperative evaluation goal appeared as detection of the most active elements of the epileptic system. evaluation of the variants of their interrelations and pathways, and the consequence of epileptic discharge spread in each individual patient. The deep electrode studies revealed the different variants of architecture of the epileptic systems and spread of epileptic discharges in intractable epilepsy, which influenced the surgical strategy and outcome. First, it was found, at least in our cohort of patients, the almost constant bilateral involvement of amygdala-hippocampal complexes in the epileptic process. A strictly unilateral mesiobasal epileptic focus was found in 17% (16/93) of cases. For the remaining 77 patients, seemingly bilateral interictal and ictal epileptic activity was assessed as predominantly unilateral in 19% (18/93) of cases. In all other cases (59/93, 64%), the interictal as well as spontaneous ictal epileptic activity revealed the bilateral, mostly independent seizure onset and involvement of temporal lobe mesiobasal structures in the epileptic process. The degree of this involvement differed, including continuous or intermitted interictal epileptic activity in both hippocampi, spontaneous subclinical seizures in the one amygdala-hippocampal complex and persistent interictal epileptic activity in the

contralateral structure with the involvement of ipsilateral amygdala (Figure 1, A), and without amygdalar participation (Figure 1, B). It is notable that the fornical activity in Figure 1 (A) remained unchanged during continuous epileptiform activity in the right hippocampus, and suggested a relatively lower potential of right hippocampus to trigger a spreading and generalizing seizure. However, the absence of the right fornix participation in this spread suggests the propagation of epileptic discharge through fasciculus uncinatus. Hippocampal and amygdala-hippocampal seizures may develop in both temporal lobes independently, as well as simultaneously with clinical manifestations of psychomotor seizures without convulsive generalization and obvious scalp EEG changes. These different variants of seizure spread were reflected in different EEG and clinical manifestations of seizures observed in the same patient.

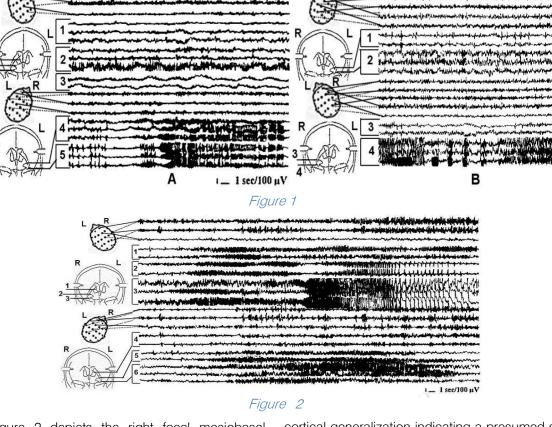

Complex Epileptic Systems

Figure 2 depicts the right focal mesiobasal seizure onset with its spread and generalization presumably through the right fornix and with preferential right cortical involvement. The involvement of the contaralateral mesiobasal structures developed later. This type of bitemporal epilepsy with secondary generalization primarily through the side of initial seizure onset is an example of when surgery might be limited to unilateral amvodala-hippocampotomy and fornicotomy. despite the involvement of contralateral mesiobasal structures.

Figure 3 depicts the bilateral spread of a right mesiobasal epileptic seizure with bilateral cingular and cortical involvement and subsequent generalization in a patient with depression and anxiety. The contralateral amygdala-hippocampal involvement develops after

cortical generalization indicating a presumed secondary fronto-temporal seizure spread into the left amygdalahippocampal complex. Additional right hippocampal focal subclinical discharge developed immediately after the cessation of a generalized seizure, emphasizing a heightened epileptogenicity of that structure, and confirmed the need of total hippocampal ablation in this patient. This case could have been also an example of unilateral right amydgala-hippocampectomy, but because of his depression and anxiety, the bilateral amygdalatomy and right hippocampotomy with bilateral cingulotomy was performed. The additional bilateral cingulotomy was performed because of the active cingular participation in the seizure propagation, in addition to severe depression and anxiety in this particular patient.

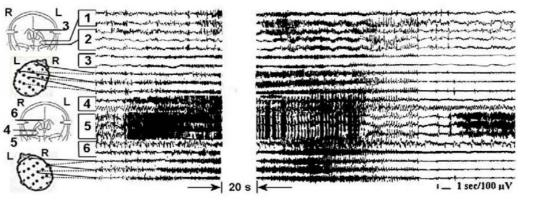

Figures 3

In our cohort of patients, we did not observe initiation of seizures at the diencephalic level. Focal hippocampal seizures may spread to the contralateral hippocampus, and bilaterally over the cortex and generalize without involvement of the anterior thalamic nuclear complex or nucleus Centrum medianum (CM). However, the involvement of thalamic CM nucleus into seizure propagation and generalization may occur through different mechanisms of seizure spread and "maintenance" (Figure 4, A and B). Figure 4 (A) depicts a left hippocampal seizure spreading contralaterally and into the fornix with generalization and continuous involvement of CM and cortex. Part B of Figure 4 pictures a secondary generalized seizure involving CM and continuing in the CM and cortex after the seizure in the initiating epileptic focus in the right amygdala-hippocampal complex had ceased. In the first case (Figure 4, A), CM may play a passive role of just "passing" the seizure through the thalamus, whereas in the second case (Figure 4, B), the non-specific thalamic CM nucleus is included in the thalamo-cortical reverberating circuit synchronizing epileptic activity at this level and maintaining a generalized seizure after the focal seizure initiating discharge had ended.

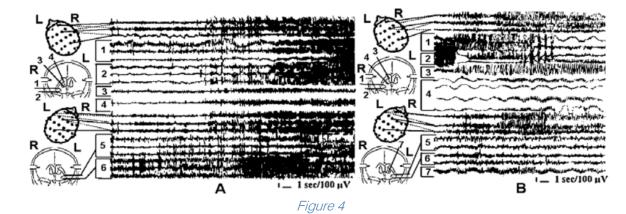

In patients with epilepsy and concurrent psycho-emotional disturbances, a fast involvement of the thalamic dorso-medial (DM) nucleus and posteromedial hypothalamus (PMH) in their generalized seizures originating from temporal lobe mesiobasal structures was frequently observed. Figure 5 presents the chronic SEEG of a patient with frequent secondary generalized complex partial seizures, interictal emotional instability, fear auras and frequent postictal twilight states with sexual aggression. It is notable that hypothalamo-thalamic entrainment develops prior to the contralateral deep and cortical spread of the initially unilateral deep temporal lobe discharge. This preferential spread of epileptic discharge might cause the specific clinical manifestations in this particular patient.

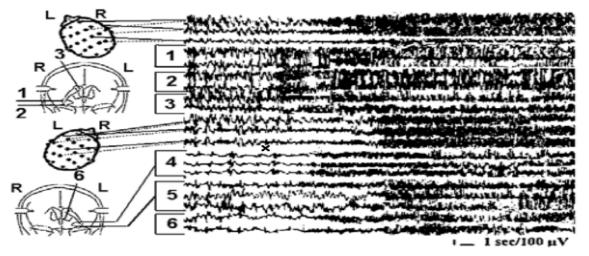

Figure 5

The types of surgeries performed for patients in Group B on the basis of detailed cliniconeurophysiologic analysis of each individual case, and outcomes of these surgeries for seizures are presented in Table 5. For Group B patients, we performed 17 unilateral amygdala-hippocampotomies, 38 bilateral amygdalatomies with unilateral hippocampotomies, 21 bilateral amygdalatomies and unilateral hippocampotomies in combination with contralateral anterior hippocampotomies. The other extratemporal lesions combined with the temporal lobe mesiobasal targets were performed based on the meticulous assessment of all evaluation data.

Table 5 : Types of surgeries performed for Group B patients and their outcomes with respect to seizures (follow-up 1-5 years). Numbers in parentheses represent the Group A patients received reoperation

| | Side Surg | e of perv ¹ | Results of surgery | | | | | | | | | | | | |
|---|------------------|---------------------------|--------------------|-------------|-------|---|---|---|---|-----|------|-------|----------|---|---|
| Types of Surgery | | | | Class I Cla | | | | | | | Clas | s III | Class IV | | |
| | R | L | Α | В | С | D | Α | В | С | D | A* | В | Α | В | С |
| Bilateral amygdalatomy hippocampotomy | 7 4 | 7 3 | 1(2) | - | 3 | - | - | - | - | - | 1 | - | - | - | - |
| 2. Bilateral amygdalatomy + hippocampotomy + fornicotomy | 12 8 3 | 12 4 9 | 2(1) | 2(1) | - | - | 1 | - | - | - | 2 | - | 2 | 1 | - |
| Bilateral amygdalatomy hippocampotomy bilateral Forel-H-tomy | 5 2 5 | 5 3 5 | - | 2 | 1 | - | - | - | - | - | - | - | 1 | 1 | - |
| 4. Bilateral amygdalatomy + hippocampotomy + fornicotomy + Forel's H-tomy | 8 5 - 4 | 8 3 4 1 | 1 | - | 2(3) | - | - | - | - | - | 2 | - | | - | - |
| 5. Bilateral amygdalatomy + hippocampotomy + cingulotomy + fasc. uncinatotomy | 6 4 4 1 | 6 2 2 4 | - | - | 1 | - | 2 | - | - | - | 1 | - | 1 | 1 | - |
| 6. Bilateral amygdalatony + hippocampotomy + ant. hippocampotomy + bilateral cingulotomy** | 5 2 2 5 | 5 3 3 5 | - | - | 1 | - | 1 | 1 | 1 | - | - | - | - | 1 | - |
| 7. Bilateral amygdalatomy + hippocampotomy + ant. hippocampotomy + DM-thalamotomy | 9 6 6 1 | 9 3 3 1 | 2(1) | - | 1(2) | - | - | 1 | - | (1) | - | - | 1 | - | - |
| 8. Bilateral amygdalatomy + hippocampotomy + ant. hippocampotomy + CM-thalamotomy | 7 5 5 3 | 7 2 2 2 | 2(1) | 1 | - | - | - | 1 | - | - | - | - | 1 | 1 | - |
| 9. Unilateral AHT*** + CM-thalamotomy + fornicotomy | 4 2 1 | 2 3 5 | 1(1) | - | - | - | 1 | - | - | - | 1 | 1 | 1 | - | - |
| 10. Unilateral AHT+ CM-thalamotomy+ Forel-H-tomy | 5 4 4 | 3 2 3- | 1 | - | 1(1) | - | - | - | 2 | - | - | - | 2 | 1 | - |
| 11. Unilateral AHT + DM-thalamotomy + PMH**** + fasc. uncinatotomy | 1 - 2 | 2 2 3 1 | - | 1 | - | - | 1 | - | - | - | - | - | - | 1 | - |
| Total patients | | | 10(6) | 6(1) | 10(6) | - | 6 | 3 | 3 | 1 | 7 | 1 | 9 | 7 | - |

¹ The numbers in these columns represent number of lesioned structure, not the number of patients.

The 39/76 patients of Class I outcome composed 51% of patients comprising Group B. Worthwhile improvement (Class I-III) was obtained for

60/76 (79%) patients, and no worthwhile improvement (Class IV) was observed for 16/76 (21%) of patients. Within Class IV results, 9/16 patients had a significant

^{*} Worthwhile improvement means 50 - 75% reduction of seizure frequency.

^{**} Cingulotomy means anterior cingular cortex and cingular bundle lesion.

^{***} AHT stands for ipsilateral amygdalatomy and subtotal hippocampotomy **** PMH means postero-medial hypothalamotomy.

reduction of seizures (Class IV, A). No seizure worsening was observed for this cohort of patients. The relapse of seizures in patients with Class I-III outcomes was observed in seven patients (12%). None of these cases became intractable again. A comparison of

outcomes with respect to seizures for Group A and Group B (Table 6) demonstrates considerably better results for Group B, especially in Engel's Classes I and II (free of seizures and rare seizures).

Table 6 : The comparison of the surgery outcomes with respect to seizures for patients of Croups A and B (follow-up1-5 years)

| Classes of outcome* | Group A | Group B |
|--------------------------------------|-----------|-----------|
| Class I Free of disabling seizures** | 4 (13%) | 39 (51%) |
| Class II Rare disabling seizures*** | 6 (19%) | 13 (17%) |
| Class III Worthwhile improvement**** | 8 (26%) | 8 (11%) |
| Class IV No worthwhile improvement | 13 (42%) | 16 (21%) |
| Total | 31 (100%) | 76 (100%) |

* According Engel et al. (1993).

** Excluding early postoperative seizures.

*** Almost seizure free.

**** 50-75% of seizure frequency reduction.

The neuropsychological assessment of intelligence at the end of hospital stay (approximately two weeks after surgery) demonstrated an initial decrement from baseline. This temporary decrement did not depend on the dominance or non-dominance of cerebral hemisphere and the number and extent of lesions. Full scale IQ scores were almost equally decreased by 5-7 points two weeks after surgery for the both groups of patients. After this postsurgical period, IQ scores for Group A patients very quickly returned to baseline. For the patients of Group B, this period of rehabilitation was delayed up to four-six months and developed even slower for patients with lower presurgical IQ scores. No remarkable further postsurgical improvement was observed for Group A patients at one and more years after surgery, whereas the increase in full scale IQ for 6-9 points was revealed for the Group B patients after six-eight months of surgery. This improvement was more evident in the patients with preoperative scores higher than 85. Unilateral hippocampal lesions were performed in 55 patients. Seventeen of these 55 were associated with ipsi- and 38/55 with bilateral

amygdalatomies. One-sided hippocampotomy associated with the partial anterior hippocampotomy combined with bilateral amygdalatomy was performed in 21 cases. Subtle changes of formal neuropsychological tests of naming were found for patients with amvodala-hippocampotomy in the dominant hemisphere and were not observed in patients with the left partial anterior hippocampotomy. These changes were more evident in patients with remarkable preoperative language impairment. We did not observe a postoperative decrease of verbal scores after the right amygdala-hippocampotomy and left anterior hippocampotomy, as well as, no decrease of performance scores after the left amygdala-hippocampotomy and

right anterior hippocampotomy. Moreover, there was an increase of the appropriate scores, which probably may be attributed to the hemisphere received a surgery limited by volume (anterior hippocampotomy), but eliminating abnormal seizure activity.

hippocampotomy Almost total in one hemisphere and anterior hippocampotomy in another did not lead to profound memory impairment or additional memory problems in our study. Behaviorally evident short-term memory deficit after such bitemporal interventions was observed in four patients for a few days after surgery, leaving the long-term memory unaffected. Patients could not recollect some events, actions, and conversation immediately proceeding the time of testing. These events lasted for 5-7 days after surgery and disappeared abruptly. Mild recent memory deficit compared to the presurgical state were detectable with memory testing for 2-6 months after surgery for 7/21 patients and did not influenced the patient's quality of life. These postsurgical memory declines were quickly reversible in the youngest patients (3/17 6-11 y.o. patients in 6-16 years range). We did not find the substantial difference in short- or long-term memory changes in patients with unilateral amygdalahippocampotomies and bilateral amygdalatomies combined with unilateral hippocampal lesions.

The most remarkable normalization of the psycho-emotional state and behavioral abnormalities was observed in seizure-free (Engel's Class I, A) and early postoperative seizure (Engel's Class I, B) patients. This improvement was observed almost immediately after surgery during the postoperative hospital stay and remained stable during the follow-up period. Psychotropic medication for these patients was quickly lowered and withdrawn. In patients, who demonstrated seizures reduction by more than for 75% and continue to have considerably less severe seizures the improvement

in the psycho emotional state was evident, but not as remarkable as in seizure-free patients. Behavioral abnormalities in this group of patients became much milder, and these patients demonstrated better psychosocial adjustment. The psychotropic regimen for these patients was significantly lowered, along with their clinical improvement. Patients who improved with respect to seizures by less than a 75% reduction in seizure frequency and failed to have modified seizure activity showed no clinically evident improvements in behavioral or emotional adjustment.

The complete or almost complete psychoemotional normalization was obtained in patients with interictal chronic depression and anxiety who received amygdalatomies in combination with cingulotomy. The best results were observed with bilateral lesions and in patients, whose presurgical expectations met the outcome in respect of seizures. The effect of surgery was clearly detectable in 2-3 weeks after surgery, and stabilization was usually observed in 6-8 months. The ictal fear, anger attacks, interictal and "preictal" mood changes, irritability, explosiveness and anxiety were better corrected with bilateral amygdalatomies in combination with postero-medial hypothalamotomy and dorso-medial thalamotomy. The remarkable normalization and stabilization of their psycho-emotional state was usually observed immediately after surgery with stabilization in 3-5 months after surgery with some individual differences, depending on the severity of preoperative symptoms, age of patients and surgery success. The histories obtained from the patients' the authors' families and observations during postoperative neurological examinations and EEG evaluations demonstrated that none of the patients showed discernible additional postsurgical deterioration of speech, memory, cognition or behavior.

The scalp EEG dynamics generally followed the course of improvement for seizures. The normalization of postsurgical EEG after the stabilization of the clinical state of the patients of GroupA, was observed in 2/4 Class I and in 2/6 Class II cases. Compared to the preoperative EEGs, no remarkable positive EEG dynamics were observed for the remaining Class I and II patients and for all patients of Classes III and IV. For the patients of Group B, the positive dynamics of postsurgical EEGs were more impressive. The EEG normalization of background activity, disappearance of focal abnormalities, interhemispheric EEG asymmetries, and discontinuation of disseminated sharp activity were observed for 35/44 Class I, 7/11 Class II, and 2/11 Class III (A) patients. Remarkable improvement first in different degrees of normalization of background activity and reducing of sharp focal and diffuse abnormalities were observed for 6/11 Class III and IV patients with no changes in the remaining five. No postoperative EEG worsening was observed during repetitive EEG

evaluations. The EEG improvement followed the clinical improvement closely in the patients with preoperative sharp activity overlapping the normal background. The process of EEG normalization in patients with initially abnormal background heralding a focal or diffuse encephalopathy developed slowly with advanced clinical improvement. For 7/10 patients with the presurgical EEG phenomenon of "forced normalization," the postsurgical evaluations revealed the disappearance of this phenomenon along with clinical and EEG improvement.

None of our patients had a worsening of their psycho-emotional 20 seizures, state or behavioral abnormalities after surgery. Previously intractable patients with outcome Classes III and IV became more \succ amenable to medication. No persistent life-threatening complications were observed. Surgical complications included one acute subdural hematoma (10 -15 ml) evacuated during the same surgical session through the burr-hole, one minor thalamic hemorrhage with mild leftsided hemiparesis, which completely resolved in two weeks of intensive care, and three cases of subcutaneous infection successfully treated with antibiotics.

V. Discussion

a) Epileptic focus and epileptic system

A large multicenter study [33] concluded that 77% of intractable epilepsy patients demonstrated 77% of success after mesial temporal lobe resections with a minimal effect on anxiety and depression. Seizures relapsed in 24% of temporal lobe resective epilepsy surgeries. Hennessy et al. [34] found that 35% of seizure relapses came from the contralateral hemisphere and 30% from the contralateral temporal region. These data demonstrate how frequently active elements of epileptic systems remain undetected, and hence persist even with contemporary technically advanced presurgical evaluation. In addition, we have to keep in mind the 30% of intractable epilepsy patients who were not considered for surgery because of multifocality of seizures, localization of epileptic focus (foci) within eloquent cortical areas, or possible gical memory impairment. The present indications for epilepsy surgery are postsurgical memory impairment.

The present indications for epilepsy surgery are based on the conception of a single epileptic focus generating the seizure, followed by seizure propagation and involvement of other brain structures. It is suggested that surgical removal of that epileptic focus should make patient seizure free. However, clinical experience and practice demonstrated multifocality of seizures in patients with intractable epilepsy and frequent relapse of seizures after such limited surgeries. This forced the surgeons to expand their surgical tactics, and perform combined resections, or multiple stereotactic lesions. Multiple lesions seemed to be necessary for the better control of epilepsy [3, 35-39]. Analysis of the literature demonstrates that even conventional resective multilobar and bihemispheric epilepsy surgery [40], combinations of topectomies with multiple subpial transections on both hemispheres, callosotomies and stereotactic amygdalahippocampotomies [41-44], and multiple cortical thermolesions [45] can be performed without neurological and neuro-psychological complications. Zemskaia et al. [46] performed bilateral one-stage stereotactic interventions on mesiobasal temporal structures or stereotactic operation on one temporal lobe and an open operation on the contralateral temporal lobe in patients with bitemporal epilepsy. These data suggest that the existing conception of an epileptic focus, especially in cases of severe intractable epilepsy, needs additional elaboration.

The concept of an epileptic focus was revised. The difficulty of identifying the precise location of brain structures initiating epileptic seizures has led some authors away from the concept of a strictly localized epileptic focus. A concept of "regional epilepsy" was conceived, which in the case of temporal lobe epilepsy, included orbital, temporal and anterior cingulate areas [47]. The author suggested that the concept of focal epilepsy being related to focal (partial) seizures through epileptic one focus or cortical area is an "overschematized simplicity" and tended to deemphasize the true complexity of disease and our fragmentary knowledge of the pathophysiology of epilepsy. Collins & Caston [48] concluded that the symptoms of focal epilepsy are not the expression of a single focus, but rather the expression of its associated According to Engel [4, 49], in cases of "circuits." intractable epilepsy the brain of the epileptic patient "appears to be abnormal in many different areas and in many different ways." So et al. [7] found that epileptic seizures arising from the same temporal lobe in the same patient could start independently in larger or smaller areas within a wide epileptogenic zone. Although many authors have articulated the coexistence of discrete epileptic foci in different brain areas, they have not presented the idea of a dynamically organized functional entity or system.

Epilepsy, especially intractable epilepsy, may be considered as a dynamic multifactoral process including alteration in neurotransmitter receptors and synaptical plasticity, ion channelopathies, and reactive autoimmunity [4, 5, 8-13]. This leads to the reorganization of neuronal circuitry and formation of a complex and individually organized epileptic system, including dominant and subdominant epileptic foci and seizure propagating pathways. Chronic and/or intraoperative depth electrode studies have demonstrated the complexity and multistructural organization of

epileptic networks in intractable epilepsy patients [7, 13, 30, 50-58]. Wiser [2, 53] and Spencer [13] systematized the results of their studies, subclassified complex partial seizures into several subtypes, and described more or less typical variants of a "cast" of structures participating in the spread and generalization of seizures originating in the temporal lobe mesiobasal structures. It was hypothesized that the epileptogenic circuit for the initiation of seizures is distributed throughout the limbic system with a possible central synchronizing process [8]. Based on this concept, the limbic epilepsy surgery failures were attributed to incomplete resections in seizure circles and more extensive resection of limbic defined contributions from the structures with contralateral limbic system were suggested [59]. Most of the authors described the interrelations of brain structures and seizure propagation variants in general, not in relation to the particular patient to whom these variants were responsible for individual diversity of illness and without a recommendation of individual surgical tactics.

All these data allow us to view severe longstanding intractable temporal lobe epilepsy not as just focal epilepsy, but as focal epilepsy with a dynamically and individually organized epileptic system [3, 11]. The concept of a single epileptic focus generating seizure followed by seizure propagation and involvement the other brain structures should be conceptualized as dominant and subdominant or dormant epileptic foci. and a network including not only pathways and structures involved in the spreading seizure, but actively participating in the epileptic process. Such insight on the problem of surgical treatment of severe longstanding intractable temporal lobe epilepsy dictates a comprehensive evaluation of patients in order to determine the interrelations between the epileptic system core elements and performing an optimal neurophysiologically guided surgical procedure for each patient.

b) Interictal and ictal activity of the epileptic system

The main limiting factor of our study is an inability to have electrodes implanted in all brain structures. We tried to, in some degree, to avoid this factor by a meticulous pre-implantation analysis of the patients' neurological status, seizure manifestations, peculiarities of these manifestations and seizure generalization, and neuro-psychological and imaging data. The analysis of deep temporal lobe electrical activity in both of our groups of long-standing intractable epilepsy patients revealed bilateral involvement of temporal lobe mesiobasal structures in the epileptic process practically in all patients. These data are consistent with results of an SEEG study of another group of our patients [28] where bilateral involvement of temporal lobe mesiobasal structures was found in 66% of patients. This raises the question of whether such bilateral amygdala-hippocampal involvement is typical for long-standing intractable epilepsy patients, and if it serves, along with other factors (multidrug resistanceassociated protein, proteins associated with drug resistance in cancer, major vault protein), as a neurophysiologic basis of epilepsy intractability.

The existence of bilateral independent or propagated epileptic activity was reported at the beginning of the depth electrode era [60-62]. The role of the commissural system and pathways of seizure interhemispheric spread were discussed by many authors [6, 20, 54, 63-66]. Clinical investigations in patients with multicontact electrodes revealed strong evidences that seizure discharges originating in the deep structures of one temporal lobe can spread to contralateral structures without prior involvement of thalamic nuclei or ipsi- and contralateral neocortex [6, 36, 53]. The important role of orbito-frontal cortex in the interhemispheric propagation of temporal lobe seizures was also demonstrated [55, 67]. All of these data indicate that the interaction of brain structures composing an epileptic system may be realized through multiple pathways.

The participation of thalamic nuclei in human epilepsy has been discussed for long time [68-70], more recently with attempts to treat epilepsy with direct brain stimulation [71-77]. In our cohort of patients we, as well as Wieser [54], did not observe an initiation of seizures in thalamic structures, but often recorded thalamic nuclei participation in the propagation of seizures (Figure 4, A) or in the "synchronization" and maintenance of seizure activity in a thalamo-cortical reverberating circle, even after initiating mesiobasal focal activity has ceased (Figure 4, B). This participation of thalamic midline nuclei in the propagation of epileptic seizures is supported by the latest experimental data [78]. A cortico-thalamic coupling of metabolism revealed using the fMRI data, probably detected such variants of thalamic participation in the epileptic process [79].

c) Varieties of surgery and indications for specific types of surgery

All of our surgeries were guided by meticulous analysis of neurophysiologic data obtained during the pre- and intraoperative evaluation of patients. The surgical interventions on the amygdala-hippocampal complexes were considered as "core" surgery, and the lesioning of other brain structures was dictated by the specific clinical, neuropsychological, and electrophysiological peculiarities of each of case. As mentioned above, an apparent unilateral epileptic focus was found in 17% (16/93) of cases. For the remaining 77 patients, bilateral interictal and ictal epileptic activity was assessed as predominantly unilateral in 18 cases (19% of all 93 patients). Unilateral surgeries were performed in all 31 patients of Group A (surgery types 1-6) and 17 patients of Group B (surgery types 9-11). Durina amygdala-hippocampotomies, we usually tried to perform a total or subtotal lesion of these structures, keeping in mind that small amygdalar lesions might be insufficient to control seizures [80]. This opinion was later supported by comparison of outcomes of stereotactic amygdala-hippocampotomy in one group of patients with lesions encompassing amygdala and 13-21mm (mean 16.8 mm) of anterior hippocampus, with another group of patients to whom anterior hippocampal lesion was extended to15-34 mm (mean 21.5 mm) [81]. The difference just of 4.7 mm gave a threefold increase The therapeutic effect of in favorable results. amygdalatomy is not only the lesion of an epileptogenic tissue and normalization of psycho-emotional state and behavior, but also prevents the spread of seizure discharges from the amygdala-hippocampal complex to the frontal lobe through the fasciculus uncinatus [82]. This may explain, in part, the success of amygdalatomy against epileptic seizures in some cases when the Issue I hippocampus was left intact [83, 84]. The second important peculiarity is that homolateral amygdala and hippocampus are practically always involved together in epileptogenesis. The hippocampus was considered as XIV a core part of the "medial emotional circle" [85]. Later, Volume the "baso-lateral emotional circle" was described with the amygdala as its important part [86]. In epilepsy, besides seizure generation, the combined abnormal functioning of these two structures is responsible for psycho-emotional and behavioral abnormalities, and makes both of these structures important double targets for the treatment of intractable epilepsy patients with psycho-emotional and behavioral disturbances.

Medical Research (A) In the patients with interictal, preictal, and postictal psycho-emotional disturbances, the thalamic, hypoth-alamic, and limbic cortical structures are consistently involved in the epileptic process. Recent studies found that postictal psychoses in partial epilepsy is associated with broadly and bitemporally distributed epileptogenic network [87]. Our previous investigations with chronically implanted electrodes demonstrated a direct interrelation between amygdalar and hippocampal Global and exacerbation psycho-emotional activity of abnormalities in epileptic patients [3, 88]. It was concluded that ictal fear is related to pathology of the amygdala and that it, like the hippocampus, is an important substrate of temporal lobe epilepsy [89]. Later, metabolic changes were described in the head of the hippocampus in patients with ictal fear [90]. Cinculate participation in partial epilepsy was reported earlier [91, 92]. We found that cingulate involvement in the process of seizure generalization was frequently psycho-emotional observed in patients with disturbances, especially with depression and anxiety as

ournal of

2014

Year

Version J

a major complaint confirmed with neuro-psychological testing. This cingulate involvement was usually characterized by rapid contralateral cingular spread and subsequent spread to the frontal cortex. Thalamic dorso-medial nucleus (DM) and postero-medial hypothalamus are frequently involved in the seizure spread in patients with interictal, preictal fear and rage attacks, postictal twilight states and hypersexual behavior.

The difference between Group B patients who underwent unilateral surgery is that in addition to amygdala-hippocampotomy, cryo-lesions in CM and fornix (type 9 surgery), CM and Forel-H-field (type of surgery 10), and DM, PMH, and fasciculus uncinatus (type of surgery 11) were performed. CM lesions were performed because of SEEG verified participation of this nucleus in the propagation and synchronization of seizure activity (Figure 4). Fornicotomy was performed because of frequent secondary generalization of seizures and SEEG-verification of fornical involvement (Figure 2). Forel-H-tomy was performed because of fast secondary seizure generalization after spread over ipsilateral frontal cortex and fornix preceding contralateral involvement. DM and postero-medial hypothalamic lesions were performed on patients with major psycho-emotional disturbances and SEEG verification of the involvement of these structures in the epileptic process. Fasciculus uncinatus lesions were performed because of fast clinical generalization of unilateral focal seizures and predominant involvement of homolateral fronto-temporal areas in the seizure spread (Figure 5).

The same criteria of choosing additional targets inside the epileptic system were used during bilateral surgeries with some additional peculiarities. Bilateral amygdalotomy was performed for all 59 bilateral surgery patients of Group B (surgery types 1-8). The indications for bilateral amygdalatomy were a high level of interictal epileptic activity in both amygdalae without obvious prevalence, participation in subclinical and clinical seizures developing in both temporal lobes, and, in most cases, evident psycho-emotional disturbances. For the 21 patients of Group B, we performed total hippocampotomy on one side and partial anterior hippocampotomy on the contralateral side (surgery types 6-8). The criteria to perform these asymmetric surgeries on both hippocampi were apparent bitemporal independent EEG/SEEG onset of seizures in both hippocampi, the distinctive manifestations of the clinical seizures, and mutually suppressive interactions of hippocampal epileptic foci, heralding possible activation of another hippocampal epileptic focus after the ablation of one of them [28, 31]. Before performing full-size partial anterior hippocampotomy, we undertook an additional study of 10 similar patients (not included in this series) with small control electrolytic anterior

f) Surgery outcomes regarding the seizures and psycho-emotional abnormalities

A relapse of seizures in patients with Class I-III outcomes was observed in 7 patients (12%). The relapse of seizures during 1-5 years of follow-up is higher than that recently reported (4%) after temporal lobe resective surgery [93], but there is a considerable difference between the groups of patients and indications for surgery. These results, comparable to resective temporal lobe epilepsy surgery results, are obtained with patients who usually remain beyond the scope of indications for surgery and do not expect any help.

The comparison of outcomes with respect to seizures in Group A and Group B (Table 3) demonstrates considerably better results for group B, especially for Engel's Classes I and II (free of seizures and rare seizures). These data indicate that the efficacy of multitarget lesioning of the key elements of the epileptic system is comparable (Table 6) with the 46% to 78% of successful results of temporal lobectomy in patients with strongly localized unilateral temporal lobe epileptic foci [14, 33, 94, 95].

The main obstacle and concern with epilepsy surgery of patients with poorly localized or bitemporal epileptic foci, suggesting a multifocality of seizures, psycho-emotional and psycho-social problems, are a dread of such surgery complications as memory and personality impairment. This fear stems from Klüver & Bucy's [96] findings, which demonstrated that bilateral resection of temporal lobes including temporal lobe cortex, hippocampus, and amygdala produces a "psychic blindness" syndrome in monkeys. Later. Scoville [97], and Scoville & Milner [98] described recent memory loss after bilateral hippocampal lesions. A review of these cases did not reveal a precise surgery limited with hippocampal ablations, but rather extensive bilateral resection of the medial surface which extended 8 cm posteriorly from the tip of temporal lobe, performed through Scoville's bilateral fronto-orbital Terzian & Ore [99] described bilateral approach. temporal lobe resections both extended up to the vein of Labbe in a patient with bilateral independent EEG epileptic foci who exhibited some elements of Klüver-Bucy syndrome associated with severe memory loss. Apparently, the volumes of these surgeries, number and extend of bilaterally resected temporal lobe structures including lateral, basal cortex, hippocampal, parahippocampal gyri and entorinal cortex are not comparable with precise and controllable stereotactic lesions, which do not include the whole extent of both hippocampi. The dependence of the degree of

cognitive, learning, and memory functions on the degree of surgical intervention and surgical approach was also reported by Wieser & Yasarqil [100], who found less or even no impairment after selective amygdalahippocampectomy compared to anterior temporal lobectomy. Many authors attribute the memory impairment after experimental or clinical temporal lobes ablation to the different parts of temporal lobe cortex. Ojemann & Dodrill [101] emphasized the importance of temporal lobe lateral cortex for verbal memory. Joo et al. [102] found that the resection of inferior and basal temporal lobe gyri leads to an impairment of verbal memory. Halgren et al. [103] recorded neuronal unit activity in the mesiobasal structures during psychological tests and found that only hippocampal gyrus neurons responded during recent memory recall.

The participation of specifically hippocampal gyrus in recent memory mechanisms is confirmed by intact recent memory after bilateral fornicotomy [104, 105] and with disrupting memory with cingulum stimulation [106].

The almost total hippocampotomy in one hemisphere and anterior hippocampotomy in another without any additional lesions in temporal lobe cortex. especially the hippocampal gyrus, did not lead to profound memory impairment or additional memory problems in our study. Behaviorally evident short-term memory deficit after such bitemporal interventions was observed in four patients a few days after surgery, leaving long-term memory unaffected. We did not find a substantial difference in short- or long-term memory changes in patients with unilateral amygdalahippocampotomies and bilateral amygdalatomies combined with unilateral hippocampal lesions. The elucidation of mild or moderate postsurgical memory changes in the most of our patients was probably impeded because of their presurgically impaired memory. Such subtle postsurgical memory changes might be explained with continuous or intermitted discharges in the amygdala- hippocampal complex already functionally "resected" these structures, and their real surgical ablation did not add a further deficit. We did not observe a postoperative decrease of verbal scores after right amygdala-hippocampotomy and left anterior hippocampotomy, as well as no decrease of performance scores after left amvadalahippocampotomy and right anterior hippocampotomy. Moreover, there was an increase of these scores of a few points, probably because of an absence or decrease of a disturbing influence of intermitted or constant epileptic activity in the contralateral epileptic focus. The amelioration and return to normal social life and in some cases even rise in IQ for epileptic patients after bilateral amvadalatomv and unilateral hippocampotomy have been reported [107, 108].

Persistant abnormal activity in mesiobasal temporal lobe structures has the same disturbing effect

on cognitive, learning, and memory function as their ablation. Transient retrograde amnesia was also observed after widespread disruption of the mesial temporal lobe by electric stimulation [109, 110]. It is found that subclinical discharges may be associated with transitory cognitive impairment detectable by appropriate psychological testing [111] In epilepsv patients with implanted depth electrodes, it was found that fast spiking in the hippocampus might be responsible for the memory deficits in patients with epilepsy [112]. These data support the hypothesis that subclinical epileptic activity in the hippocampus disables its normal functioning and may simulate its "functional ablation." The absence of substantial difference in short- or long-term memory changes in patients with unilateral amvodala-hippocampotomies and bilateral amygdalatomies combined with unilateral hippocampal lesions suggests limited amygdala participation in the processes of memory. We already reported successful stereotactic amygdalatomy in 8/14 bitemporal epilepsy patients who developed an activation of the contralateral epileptic foci after temporal lobotomy [28]. These results are supported by data that even large bilateral amygdala lesions fail to affect learning or retention of verbal materials [113].

Seizure-free patients achieved significant and stable improvements in behavioral and emotional adjustment approximately six months after surgery, whereas in patients with less favorable outcomes for seizures this adjustment was less evident and stabilized at lower level in eight months to one year. In 10 patients with presurgical anger attacks, aggression, periodic psychotic states, and EEG phenomenon of "forced normalization" [114], postsurgical evaluations revealed the disappearance of this phenomenon for seven patients, along with clinical and EEG improvement. SEEG evaluations revealed a high level of interictal and ictal epileptic activity in the amygdala with involvement of the posterior hypothalamus thalamic dorso-medial nucleus. Our previous studies performed with chronically implanted deep electrodes demonstrated that despite the "normalization" of the scalp EEG, anger attacks, destructive behavior, and sexual aggression are consistent with increased intermittent epileptic activity and "subclinical" epileptic seizures in temporo-limbic structures [115]. These findings are important in terms of clinical, EEG, and behavioral assessment of the results of surgery. For patients who exhibited a reduction or complete cessation of convulsive or psychomotor seizures after surgery with evident EEG improvement, but demonstrate unchanged or increased psycho-emotional and behavioral disturbances, it is necessary to be careful with the final assessment of surgery outcome. This group of patients represents a "group of risks," and relapse of clinical seizures in this group may be more likely.

VI. CONCLUSION

Our results demonstrate that multitarget electrophysiologically guided stereotactic surgery can have a beneficiary effect on seizure frequency and severity, normalize psycho-emotional state and behavior in longstanding intractable epilepsy patients who, in most cases are not considered as optimal candidates for resective epilepsy surgery. Correctly and carefully planed multitarget stereotactic surgery does not necessarily lead to additional and stable postoperative declinies in intelligence, learning, and especially memory, and the benefits of seizure control definitely outweigh the risk of further cognitive decline. Moreover, according to the extent of surgery and results obtained, this tactic can be considered as a minimally invasive approach to intractable epilepsy surgery. This article does not intent to replace resective epilepsy surgery when it can be highly beneficial. The aim of this study is to advocate the resurgence of electrophysiologically guided stereotactic lesional epilepsy surgery, based on applied existing knowledge practically about sophisticated epileptic systems in cases of severe intractable epilepsy, as well as, the implementation of more effective lesional methods. This approach to epilepsy surgery may include different reasonable combinations of resective, stereotactic lesional, stimulation and cortical transection techniques directed toward beneficiary treatment of these intractable epilepsy patients.

VII. Acknowledgments

The authors thank Dr. Vernon L. Towle, Ph.D., for very helpful comments and help in manuscript preparation.

We confirm that we have read the Journal's position on issues involved in ethical publications and affirm that this report is consistent with these guidelines.

References Références Referencias

- Berg AT, Vickrey BG, Langfitt JT, Sperling MR, Walczak TS, Shinnar S, Bazil CW, Pacia SV, Spencer SS. Multicenter Study of Epilepsy Surgery. The multicenter study of epilepsy surgery: recruitment and selection for surgery. Epilepsia 2003;44:1425-1433,.
- Wieser HG, Meles HP, Bernoulli C, Siegfried J. Clinical and Chronotopographic Psychomotor Seizure Patterns. (SEEG Study with Reference to Postoperative Results). Acta Neurochir (Wien) 1980;Suppl. 30:103-112.
- Chkhenkeli SA. Neurophysiologic basis and Results of Combined Stereotactic Surgical Treatment of Complex Forms of Epileptic Seizures [in Russ]. Zh Nevropatol I Psikhiat Im S-S-Korsakova 1982;82:891-901.

- Engel J, Jr. New Concepts of the Epileptic Focus. in Wieser HG, Speckmann EJ, Engel J. editors. The Epileptic Focus. London. J. Libbey & Company, 1987. p 83-94.
- 5. Engel, J Jr. Surgery for seizures. New Engl J Med 1996;334:647-652.
- Spencer SS, Williamson PD, Spencer DD, Mattson RH. Human Hippocampal Seizure Spread Studied by Depth and Subdural recording: The Hippocampal Comm-issure. Epilepsia 1987;28: 479-489
- So N, Gloor P, Quesney F, Jones-Gotman M, Olivier A, Andermann F: Depth electrode investigations in patients with bitemporal epileptiform abnormalities. Ann Neurol 1989; 25:423-431.
- Bertram EH, Zhang DX, Mangan PS, Fountain NB, Rempe D. Functional anatomy of limbic epilepsy: a proposal for central synchronization of a diffusely hyperexcitable network. Epilepsy Res 1998;32:194-205.
- 9. Bertram EH, Mangan PS, Zhang DX, Scott CA, Williamson JM. The midline thalamus: alterations and a potential role in limbic epilepsy. Epilepsia 2001;42:967-978.
- Arroyo S, Brodie MJ, Avanzini G, Baumgartner C, Chiron C, Dulac O, French JA, Serratosa JM. Is refractory epilepsy preventable? Epilepsia 2002; 43:437-444.
- Chkhenkeli SA, Milton J. Dynamic Epileptic System Versus Static Epileptic Foci? in Milton J. and Jung P, editors. Epilepsy as a Dynamic Disease. Berlin, Heidelberg, New York, Springer-Verlag, 2002. p. 23-36.
- Kwan P, Brodie MJ. Refractory epilepsy: a progressive, intractable but preventable condition? Seizure 2002;11:77-84.
- 13. Spencer SS. Neural Networks in Human Epilepsy: Evidence of and Implications for Treatment. Epilepsia 2002;43:219-27.
- Sindou M, Guenot M, Isnard J, Ryvlin P, Fischer C, Mauguière F. Temporo-mesial epilepsy surgery: outcome and complications in 100 consecutive adult patients. Acta Neurochir (Wien) 2006;148:39-45.
- 15. McIntyre DC, Gilby KL. Mapping seizure pathways in the temporal lobe. Epilepsia 2008;49:23-30.
- Parrent AG, Lozano AM. Stereotactic Surgery for Temporal Lobe Epilepsy. Can J Neurol Sci 2000;27:S79-84.
- Talairach J, Szikla G, Tournoux P, Corredor H, Kvasina T. Atlas d'anatomie stéréotaxique du téléncéphale [in French]. Paris. Masson et Gie. 1967.
- 18. Chkhenkeli SA, Nadvornik P, Šramka M. Analysis of coordinate systems of intracerebral structures and

optimization of stereotactic computation for the posterior longitudinal approach to the hippocampus [in Russ]. Zh Vopr Neirokhir Im N-N- Burdenko 1979;5:30-34.

- 19. Mark LP, Daniels DL, Naldich TP, Yetkin Z, Borne JA. The Hippocampus. *Am J* Neuroradiol 1993;14:709-712.
- 20. Gloor P. The Temporal Lobe and Limbic System. New York, Oxford Univ Press. 1997.
- 21. Blatt GJ, Rosene DL. Organization of direct hippocampal efferent projections to the cerebral cortex of the rhesus monkey: projections from CA1, presubiculum, and subiculum to the temporal lobe. J Comp Neurol 1998;392:92-114.
- 22. Murphy GM Jr, Inger P, Mark K, Lin J, Morrice W, Gee C, Gan S, Korp B. Volumetric asymmetry in the human amygdaloid complex. J Hirnforsch 1987;28:281-289.
- Watson C, Andermann F, Gloor P, Jones-Gotman M, Peters T, Evans A, Olivier A, Melanson D, Leroux G. Anatomic basis of amygdaloid and hippocampal volume measurement by magnetic resonance imaging. Neurology 1992;42:1743-1750.
- 24. Chkhenkeli SA. Rostral cingulotomy in surgical treatment of epilepsy [in Russ]. Bull of the Georgian Acad of Sci 1979;94:725-728.
- 25. Foltz EL, White LE. Pain "relief" by frontal cingulotomy. J Neurosurg 1962;19:89-100.
- 26. Jinnai D, Mukava J. Forel-H-tomy for the Treatment of Epilepsy. Confin Neurol 1970;32:307-315.
- 27. Sano K. Sedative stereoencephalotomy: fornicotomy, upper mesencephalic reticulotomy and postero-medial hypothalamotomy. Prog Brain Res 1966;21:350-372.
- Chkhenkeli SA, Towle VL, Lortkipanidze GS, Spire J.-P, Bregvadze ESh, Hunter JD, Kohrman M, Frim DM. Mutually suppressive interrelations of symmetric epileptic foci in bitemporal epilepsy and their inhibitory stimulation. Clin Neurol Neurosurg 2007;109:7-22.
- 29. Gordon B, Lesser RP, Rance NE, Hart J Jr, Webber R, Uematsu S, Fisher RS. Parameters for direct cortical electrical stimulation in the human: histopathologic confirmation. Electroencephalogr Clin Neurophysiol 1990;75:371-377.
- 30. Chkhenkeli SA, Šramka M. *Epilepsy and Its Surgical Treatment.* V.1. Bratislava, Slovak Academy of Sciences Pub. "VEDA". 1991. 293 pp.
- Chkhenkeli SA. Analysis of several causes of inadequate surgical treatment of epilepsy [in Russ]. Zh Vopr Neirokhir Im N-N- Burdenko 1981;3:47-55.
- 32. Kandel El. Functional and stereotactic surgery. New-York-London. Plenum Press. 1989. 695 pp.
- 33. Spencer SS, Berg AT, Vickrey BG, Sperling MR, Bazil CW, Shinnar S, Langfitt JT, Walczak TS, Pacia

SV, Ebrahimi N, Frobish D. Multicenter Study of Epilepsy Surgery. Initial outcomes in the Multicenter Study of Epilepsy Surgery. Neurology 2003;61:1680-1685.

- 34. Hennessy MJ, Elwes RDC, Binnie CD, Polkey CE. Failed surgery for epilepsy. A study of persistence and recurrence of seizures following temporal resection. Brain 2000;123:2445-2466.
- 35. Brown HB. Further experience with multiple limbic targets for schizophrenia and aggression in Surgical approaches in psychiatry. Cambridge Univ Press. 1972. p189-195.
- 36. Mathai KV, Taori GM. Stereotaxic destruction of ansa and fasciculus lenticularis in the control of epilepsy. Neurology (Bombay) 1972; 20:169-174.
- Bouchard G, Umbach W. Indication for the open and stereotactic brain surgery in epilepsy, in Fusek I., Kunz Z, editorss. Present *limits in neurosurgery*. Prague. Avicenum. 1972. p 403-406.
- Marossero F, Ravagnati L, Sironi VA, Miserocchi G, Franzini A, Ettorre G, Cabrini GP. Late Results of Stereotactic Radiofrequency Lesions in Epilepsy. Acta Neurochir (Wien) 1980;Suppl. 30:145-149.
- Pendl G, Grunert P, Graf M, Czech T. Surgical treatment of epilepsy. Neurochirurgia (Stuttg) 1990; Suppl 1:27-29.
- Munari C, Francione S, Kahane P, Hoffman D, Tassi L, Lo Russo G, Benabid AL. Multilobar Resections for the Control of Epilepsy, in Schmidec HH, Sweet WH. (eds) *Operative Neurosurgical Techniques*. Philadelphia. WB Saunders. 1995. p 1323-1339.
- 41. Patil AA, Andrews RV, Johnson M, Rodriguez-Sierra JF. Is epilepsy surgery on both hemispheres effective? Stereotact Funct Neurosurg 2004;82:214-221.
- 42. Patil AA, Andrews R, Torkelson R. Minimally invasive surgical approach for intractable seizure. Stereotact Funct Neurosurg 1995a; 65:86-89
- 43. Patil AA, Andrews R, Torkelson R. Stereotactic volumetric radiofrequency lesioning of intracranial structures for control of intractable seizures. Stereotact Funct Neurosurg 1995b; 64:123-133.
- 44. Patil AA, Andrews RV, Torkelson R. Surgical treatment of intractable seizures with multilobar or bihemispheric seizure foci (MLBHSF). Surg Neurol 1997;47:72-77.
- Guénot M, Isnard J, Ryvlin P, Fischer C, Mauguière F, Sindou M. SEEG-guided RF thermocoagulation of epileptic foci: feasibility, safety, and preliminary results. Epilepsia 2004;45:1368-1374.
- Zemskaya AG, Riabukha NP, Garmashov IA. The surgical treatment procedure and results in multifocal epilepsy [in Russ]. Zh Vopr Neirokhir Im N N Burdenko 1990;1:15-17.

201

- 47. Ludwig BI, Ajmone-Marsan C, Van Buren J. Depth and Direct Cortical Recording in Seizure Disorders of Extratemporal Origin. Neurology 1976;26:1085-1099.
- 48. Collins RC, Caston TV. Functional anatomy of occipital lobe seizures: an experimental study in rats. Neurology 1979;29:705-716.
- Engel J, Jr. Functional exploration of the human epileptic brain and their therapeutic implications. Electroencephalogr Clin Neurophysiol 1990; 76:296-316.
- Talairach J, Bancaud J. Stereotactic approach to epilepsy: methodology of anatomo-functional stereotactic investigations. Prog Neurol Surg 1973;5:297-354.
- 51. Gloor P, Olivier A, Ives J. Prolonged seizure monitoring with stereotaxically implanted depth electrodes in patients with bilateral interictal temporal epileptic foci: how bilateral is bitemporal epilepsy? in Wada JA, Penry JK, editors. Advances in Epileptology. New York. Raven Press. 1980. p 83-88.
- 52. Wieser HG. Electroclinical Features of the psychomotor seizures. Stuttgart-London: G. Fischer-Butterworths. 1983.
- Wieser HG. Human Limbic Seizures: EEG studies, origin, and patterns of spread, in Meldrum BS, Ferrendelli JA, Wieser HG, editors. Anatomy of Epileptogenesis. London. John Libbey, 1988. p 127-138.
- 54. Lieb J, Babb T, Engel J, Darcey T. Propagation pathways of interhemispheric seizure discharge compared in human and animal hippocampal epilepsy, in Engel J. Jr., editors. Fundamental mechanisms of human brain function. New-York. Raven Press. 1987. p 165-170.
- 55. Lieb JP, Dasheiff RM, Engel J Jr. Role of the frontal lobes in the propagation of mesial temporal lobe seizures. Epilepsia 1991;32:822-837.
- 56. Engel J, Jr. Intracerebral Recordings: Organization of the Human Epileptogenic Region. Journal of Clin Neurophysiol 11993;0:90-98.
- 57. Wennberg R, Arruda F, Quensey LF, Olivier A. Preeminence of extrahippocampal structures in the generation of mesial temporal seizures: evidence from human depth electrode recordings. Epilepsia 2002;43:716-26.
- Wennberg R, Quesney F, Olivier A, Dubeau F. Mesial temporal versus lateral temporal interictal epileptiform activity: comparison of chronic and acute intracranial recordings. Electroencephalogr Clin Neurophysiol 1997;102:486-494.
- 59. Bertram EH. Why does surgery fail to cure limbic epilepsy? Seizure functional anatomy may hold the answer. Epilepsy Res 2003;56:93-99.

- 60. Bickford RG. The Application of Depth Electroencephalography in Some Varieties of Epilepsy. Electroencephalogr Clin Neurophysiol 1956;8:526-527.
- 61. Ajmone-Marsan C, Van Buren JM: Epileptiform activity in cortical and subcortical structures in the temporal lobe of man, in Baldwin M, and Bailey P, editors. Temporal Lobe Epilepsy. Springfield, Ch.C.Thomas. 1958, p 78-108.
- 62. Fisher-Williams M., Cooper RA. Depth recording from the human brain in epilepsy. Electroencephalogr Clin Neurophysiol 1963;15:568-587.
- 63. Fernandes de Lima VM, Pijn JP, Nunes FC, Lopes da Silva F. The role of hippocampal commissures in the interhemispheric transfer of epileptiform afterdischarges in the rat: a study using linear and non-linear regression analysis. Electroencephalogr Clin Neurophysiol 1990;76:520-539.
- 64. Bertashius KM. Propagation of human complexpartial seizures: a correlation analysis. Electroencephalogr Clin Neurophysiol 1991;78:333-340.
- 65. Hirsh LJ, Spencer SS, Spencer DD, Williamson PD, Mattson RH. Temporal lobectomy in patients with bitemporal epilepsy defined by depth electroencephalography. Ann Neurol 1991;30:347-356.
- 66. Gloor P, Salanova V, Olivier A, Quesney LF. The human dorsal hippocampal commissure. An anatomically identifiable and functional pathway. Brain 1993; 116: 1249-1273.
- Wilson C, Engel J. Electrical stimulation of the human epileptic limbic cortex, in Devinski O, Beric A, Dogali M, editors. Electrical and magnetic stimulation of the brain and spinal cord. V.8 New York, Raven Press, 1993. p 103-113.
- 68. Penfield W, Jasper HH. Highest level seizures. Ann Res Nerv Ment Dis Proc 1947;26:252-271.
- 69. Rossi GF, Walter RD, Crandal PH. Generalized Spike and Wave Discharges and Nonspecific Thalamic Nuclei. A Stereotaxic Analysis. Arch Neurol 1968;19:174-183.
- 70. Williams D. The thalamus and epilepsy. Brain 1965;88:539-556.
- 71. Cooper IS, Upton AR. Therapeutic implications of modulation of metabolism and functional activity of cerebral cortex by chronic stimulation of cerebellum and thalamus. Biol Psychiatry 1985;20:811-813.
- 72. Velasco F, Velasco M, Ogarrio C, Fanghanel G. Electrical stimulation of the centromedian thalamic nucleus in the treatment of convulsive seizures: a preliminary report. Epilepsia 1987;28:421-430.
- Fisher RS, Uematsu S, Krauss GL, Cysyk BJ, McPherson R, Lesser RP, Gordon B, Schwerdt P, Rise M. Placebo-controlled pilot study of

centromedian thalamic stimulation in treatment of intractable seizures. Epilepsia 1992;33:841-851.

- 74. Hodaie M, Wennberg RA, Dostrovsky JO, Lozano AM. Chronic anterior thalamus stimulation for intractable epilepsy. Epilepsia 2002;43:603-608.
- 75. Kerrigan JF, Litt B, Fisher RS, Cranstoun S, French JA, Blum DE, Dichter M, Shetter A, Baltuch G, Jaggi J, Krone S, Brodie M, Rise M, Graves N. Electrical stimulation of the anterior nucleus of the thalamus for the treatment of intractable epilepsy. Epilepsia 2004;45:346-354.
- Chkhenkeli SA, Šramka M, Lortkipanidze GS, Rakviashvili TN, Bregvadze ESh, Magalashvili GE, Gagoshidze TSh, Chkhenkeli IS. Electrophysiological Effects and Clinical Results of Direct Brain Stimulation for Intractable Epilepsy. Clin Neurol Neurosurg 2004;106:318-329.
- Osorio I, Overman J, Giftakis J, Wilkinson SB. High frequency thalamic stimulation for inoperable mesial temporal epilepsy. Epilepsia 2007;48:1561-1571. Bertram EH, Zhang DX, Williamson JM. Multiple roles of midline dorsal thalamic nuclei in induction and spread of limbic seizures. Epilepsia 2008; 49:256-268.
- Detre JA, Alsop DC, Aguirre GK, Sperling MR. Coupling of cortical and thalamic ictal activity in human partial epilepsy: demonstration by functional magnetic resonance imaging. Epilepsia 1996;37:657-661.
- 79. Narabayashi H. From experiences of medial amygdalotomy on epileptics. Acta Neurochir (Wien) 1980;Suppl 30:75-81.
- Parrent AG, Blume WT. Stereotactic amygdalohippocampotomy for the treatment of medial temporal lobe epilepsy. Epilepsia 1999;40:1408-1416.
- Klingler J, Gloor P. The connection of the amygdale and of the anterior temporal cortex in the human brain. J Comp Neurol 1960;115:333-359.
- Narabayashi H, Nagao T, Sato Y, Yoshida M, Nagahata M. Stereotactic amygdalatomy for behavioral disorders. Arch Neurology 1963;9:1-16.
- Schwab RS, Sweet WH, Mark VH, Kjellberg RN, Ervin FR. Treatment of intractable temporal lobe epilepsy by stereotactic amygdale lesions. Trans Amer Neurol Ass 1965;90:12-19.
- 84. Papez JW. A proposed mechanism of emotion. Arch Neurol Psychiat 1937;38:725-743.
- Livingston KE, Escobar A. Anatomical bias of the limbic system concept. A proposed reorientation. Arch Neurol 1971;21:17-21.
- Alper K, Kuzniecky R, Carlson C, Barr WB, Vorkas Ck, Patel JG, Carrelli AL, Starner K, Flom PL, Devinsky O. Postictal psychosis in partial Epilepsy: A case-Control Study. Ann Neurol 2008;63:602-610.

- 87. Saradzhishvili PM, Chkhenkeli SA, Okudzhava VM. The role of the amygdalar complex in the central mechanisms of emotional reactions [in Russ]. Fiziologiya Cheloveka 1977;3:195-201.
- Cendes F, Andermann F, Gloor P, Gambardella A, Lopes-Cendes I, Watson C, Evans A, Carpenter S, Olivier A. Relationship between atrophy of the amygdala and ictal fear in temporal lobe epilepsy. Brain 1994;117:739-46.
- 89. Feichtinger M, Pauli E, Schafer I, Eberhardt KW, Tomandl B, Huk J, Stefan H. Ictal fear in temporal lobe epilepsy: surgical outcome and focal hippocampal changes revealed by proton magnetic resonance spectroscopy imaging. Arch Neurol 2001;58:771-777
- 90. Mazars G. Criteria for identifying cingulate epilepsies. Epilepsia 1970;11:41-47.
- Crandal PH. Developments from direct recordings from epileptogenic regions in the surgical treatment of partial epilepsies, in Brazier MAB, editors.
 Epilepsy: Its Phenomena in man. New York, Academic Press. 1973. p 287-310.
- 92. Sperling MR, Nei M, Zangaladze A, Sharan AD, Mintzer SE, Skidmore C, Evans JG, Schilling CA, Asadi-Pooya AA. Prognosis after late relapse following epilepsy surgery. Epilepsy Res 2008;78:77-81.
- 93. Wiebe S, Blume WT, Girvin JP, Eliasziw M. Effectiveness and Efficiency of Surgery for Temporal Lobe Epilepsy Study Group. A randomized, controlled trial of surgery for temporal-lobe epilepsy. N Engl J Med 2001;345:311-318.
- 94. Jutila L, Immonen A, Mervaala E, Partanen J, Partanen K, Puranen M, Kalviainen R, Alafuzoff I, Hurskainen H, Vapalahti M, Ylinen A. Long term outcome of temporal lobe epilepsy surgery: analyses of 140 consecutive patients. J Neurol Neurosurg Psychiatry 2002;73:486-94.
- Klüver H, Bucy PC. "Psychic blindness" and other symptoms following bilateral temporal lobectomy in rhesus monkeys. Am J Physiol 1937;119:352.
- 96. Scoville WB. The Limbic Lobe in Man. J Neurosurg 1954;11:64-66.
- Scoville W, Milner B. Loss of memory after bilateral hippocampal lesions. J Neurol Neurosurg Psychiatry 1957; 20:11-21.
- Terzian H, Ore GD. Syndrome of Kluver and Bucy: Reproduced in Man by Bilateral Removal of the Temporal Lobes. Neurology 1955;5:373-380.
- 99. Wieser HG, Yasargil MG. Selective amygdalohippocampectomy as a surgical treatment of mesiobasal limbic epilepsy. Surg Neurol 1982;17:445-457.
- 100. Ojemann GA, Dodrill CB. Verbal memory deficits after left temporal lobectomy for epilepsy.

Mechanisms and intraoperative prediction. J Neurosurg 1985;62:101-107.

- 101. Joo EY, Han HJ, Lee EK, Choi S, Jin JH, Kim JH, Tae WS, Seo DW, Hong SC, Lee M, Hong SB. Resection extent versus postoperative outcomes of seizure and memory in mesial temporal lobe epilepsy. Seizure 2005;14:541-551.
- 102. Halgren E, Babb TL, Crandall PH. Activity of human hippocampal formation and amygdala neurons during memory testing. Electroencephalogr Clin Neurophysiol 1978;45:585-601.
- 103. Sugita K, Doi T, Mutsuga N, Takaoka Y. Clinical study of fornicotomy for psychomotor epilepsy and behavior disorders, in Umbach W, editor. Special Topics in Stereotaxis. Stuttgart. Hippocrates-Verlag. 1971. p 42-52.
- 104. Ommaya AK, Fedio P: The contribution of cingulum and hippocampal structures to memory man. Confin Neurol 1972;34:398-411.
- 105. Mempel E, Witkiewicz B, Stadnicki R, Luczywek E, Kucinski L, Pawlowski G, Nowak J. The Effect of Medial Amygdalatomy and Anterior Hippocampectomy on Behavior and Seizures in Epileptic Patients. Acta Neurochir (Wien) 1980;Suppl. 30:61-167.
- 106. Luczywek E, Mempel E. Memory and Learning in Epileptic Patients Treated by Amygdalatomy and Anterior Hippocampotomy. Acta Neurochir (Wien) 1980; Suppl. 30:169-175.
- 107. Bickford RG, Mulder DW, Dodge, Jr., HW, Svien HJ, Rome HP. Changes in memory function produced by electrical stimulation of the temporal lobe in man. Ass Res nerv ment Dis Proc 1958;36:227-243.
- 108. Chapman LF, Walter RD, Markham CH, Rand RW, Crandall PH. Memory changes induced by stimulation of hippocampus or amygdale in epilepsy patients with implanted electrodes. Trans Am Neurol Ass 1968;92:50-56.
- 109. Aarts JH, Binnie CD, Smit AM, Wilkins AJ. Selective cognitive impairment during focal and generalized epileptiform EEG activity. Brain 1984;107:293-308. Bridgman PA, Malamut BL, Sperling MR, Saykin AJ, O'Connor MJ. Memory during subclinical hippocampal seizures. Neurology 1989; 39:853-856.
- 110. Aggleton JP. The functional Effects of Amygdala Lesions in Humans: A Comparison with Findings from Monkeys, in: The Amygdala: Neurobiological Aspects of Emotion, Memory, and Mental Dysfunction. New York, Wiley-Liss Inc. 1992, p 485-503.
- 111. Landolt H. Serial electroencephalographic investigations during psychotic episodes in epileptic patients and during schizophrenic attacks, In: Lorentz de Haas AM, editor. Lectures on Epilepsy Amsterdam, Elsevier. 1958. p 91-133.
- 112. Chkhenkeli SA, Geladze TSh. "Forced normalization" of the EEG and Some Mechanisms of

Psychopathological Manifes-tations in Epileptics. Neuroscience & Behavioral Physiology 1982; 12: 113-117.

© 2014 Global Journals Inc. (US)